

Supplementary Figure 1. Foam-Glue Syringe.

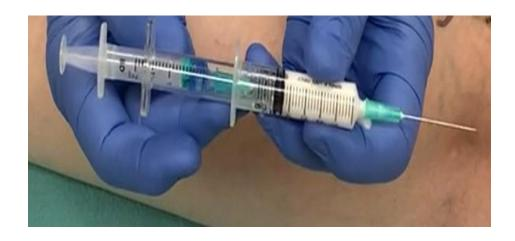

Supplementary Figure 2. Foam glue syringe system ready for treatment

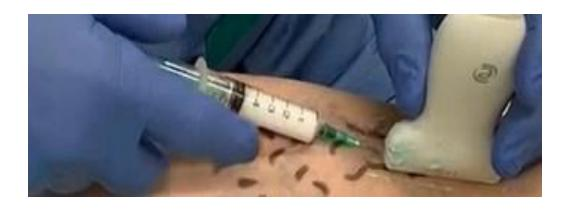

Supplementary Figure 3. Foam glue syringe system echo-guide injection.

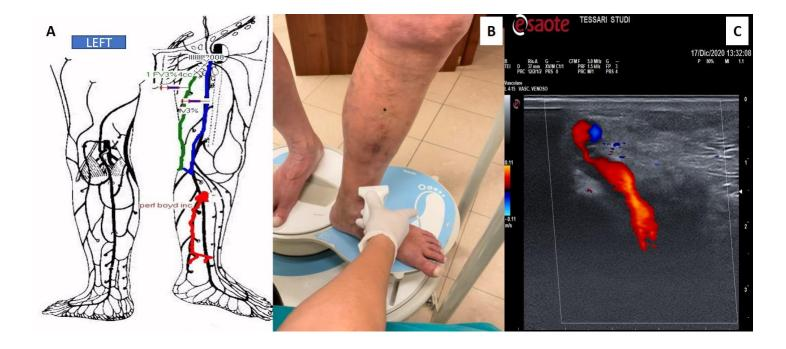

Supplementary Figure 4. A) haemodynamic cartography by Echo Color Doppler (ECD). In red, the incontinent perforant vein. **B**) leg area to be treated. **C**) reflux of Boyd's perforant vein to the ECD investigation.

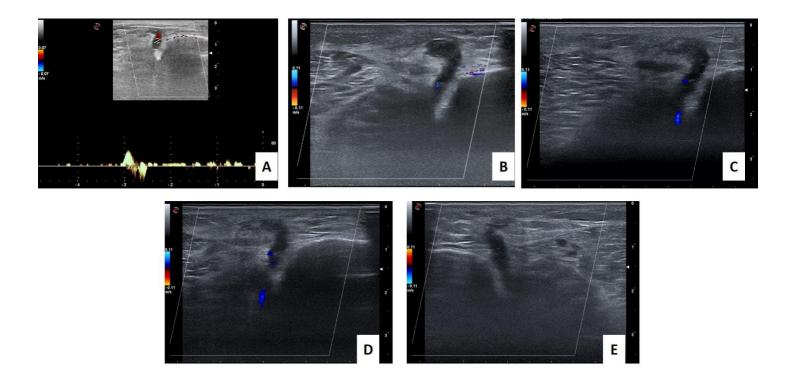

Supplementary Figure 5. Follow up case 1. **A)** no reflux by Echo Color Doppler (ECD) in Boyd's perforant at 1 month. **B)** at 3 months no reflux. **C)** check at 6 months, no reflux. **D)** check at 12 months, no reflux. **E)** after 30 months, no reflux in Boyd's perforant.

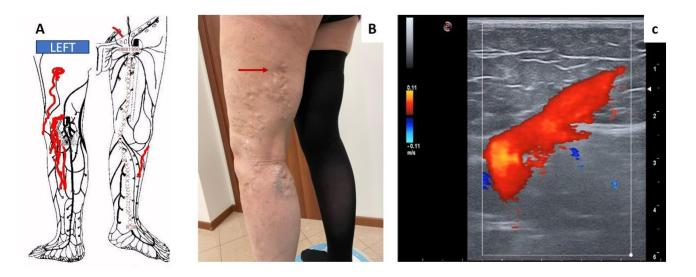

Supplementary Figure 6. A) haemodynamic cartography by Echo Color Doppler (ECD). In red, the incontinent perforant vein. **B)** leg area to be treated. **C)** reflux of perforant vein to the ECD investigation.

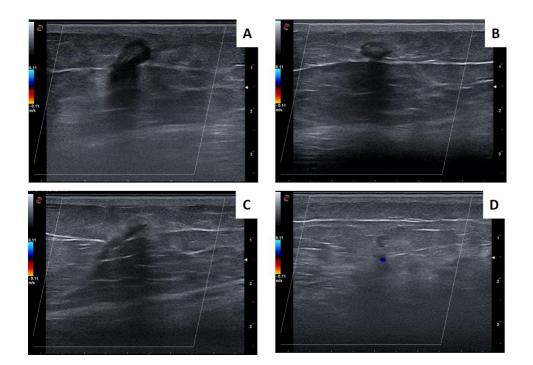

Supplementary Figure 7. Follow up case 2. **A)** no reflux by ECD in gluteal perforant at 1 month. **B)** check at 6 months, no reflux. **C)** check at 12 months, no reflux. **D)** After 30 months, no reflux in gluteal perforant.

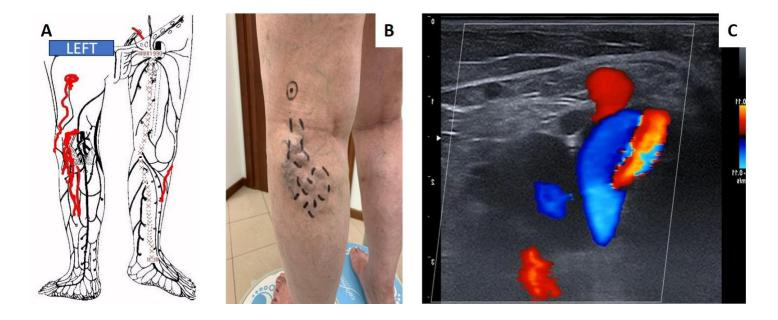

Supplementary Figure 8. A) haemodynamic cartography by Echo Color Doppler (ECD). In red, the incontinent perforant vein. **B)** leg area to be treated. **C)** reflux of perforant vein to the ECD investigation.

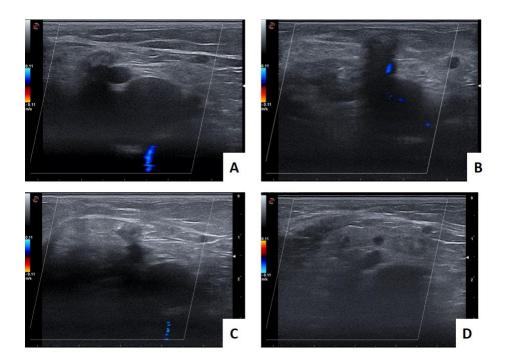

Supplementary Figure 9. Follow up case 3. **A)** no reflux by ECD in gluteal perforant at 1 month. **B)** check at 6 months, no reflux. **C)** check at 12 months, no reflux. **D)** after 24 months, no reflux in Thiery's perforant.

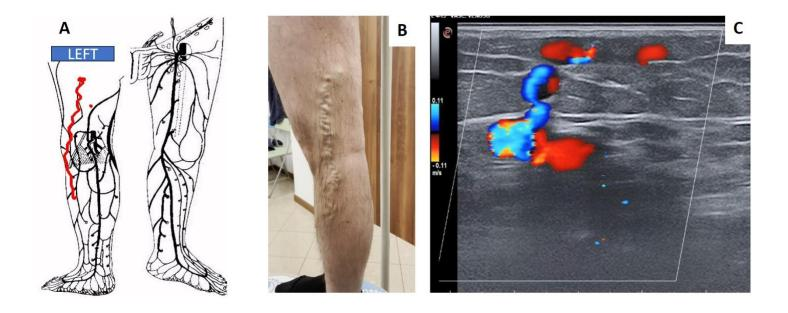

Supplementary Figure 10. A) haemodynamic cartography by Ecocolordoppler (ECD). In red, the incontinent perforant vein. **B)** leg area to be treated. **C)** reflux of perforant vein to the ECD investigation.

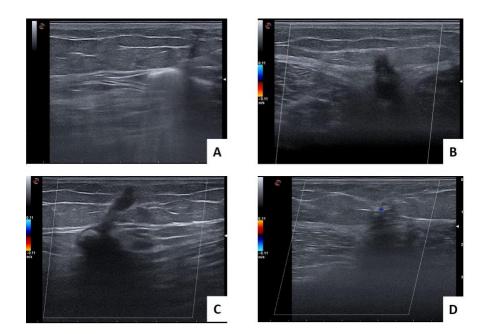

Supplementary Figure 11. Follow up case 4. **A)** foam-glue coaxial injection site. Note the hyperechogenicity on B-mode analysis. **B)** check at 6 months, no reflux. **C)** check at 12 months, no reflux. **D)** after 24 months, no reflux in atypical postero-lateral perforant vein.