

The esophageal rapunzel syndrome: a case of a trichobezoar in the esophagus

Mehmet Ağar,1 Muhammet Reha Çelik,2 Hakkı Ulutaş,3 İlham Gülçek,3 Muhammed Kalkan3

¹Department of Thoracic Surgery, Fethi Sekin City Hospital, Elazıg; ²Department of Thoracic Surgery, Medicana İnternational Hospital Ankara; ³Department of Thoracic Surgery, İnönü University, Turgut Özal Medical Center, Malatya, Turkey University, Turgut Özal Medical Center, Malatya, Turkey

Abstract

Rapunzel syndrome is a form of trichobezoar, a rare form of bezoar, especially seen in individuals with hair pulling (trichotillomania) and hair eating (tricophagia) habits, that extends from the pylorus into to the duodenum, jejunum and even the colon. We report the case of a 37-year-old woman with a trichobezoar in the esophagus, causing esophageal rupture that required an urgent surgical intervention.

Correspondence: Mehmet Ağar, Department of Thoracic Surgery, Fethi

Sekin City Hospital, 23000, Elazıg, Turkey.

Tel.: +90.5374749002

E-mail: md.mehmetagar@gmail.com

Key words: bezoar; trichobezoar; esophagus; Rapunzel syndrome.

Conflict of interest: the authors declare no conflict of interest.

Funding: none.

Availability of data and materials: all data underlying the findings are fully available.

Ethics approval and consent to participate: no ethical committee approval was required for this case report by the Department, because this article does not contain any studies with human participants or animals. Informed consent was obtained from the patient included in this study.

Consent for publication: the patient gave her written consent to use her personal data for the publication of this case report and any accompanying images.

Received for publication: 9 January 2023. Revision received: 17 February 2023. Accepted for publication: 178 February 2023.

This work is licensed under a Creative Commons Attribution 4.0 License (by-nc 4.0).

©Copyright: the Author(s), 2023 Licensee PAGEPress, Italy Emergency Care Journal 2023; 19:11145 doi:10.4081/ecj.2023.11145

Publisher's note: all claims expressed in this article are solely those of the authors and do not necessarily represent those of their affiliated organizations, or those of the publisher, the editors and the reviewers. Any product that may be evaluated in this article or claim that may be made by its manufacturer is not guaranteed or endorsed by the publisher.

Introduction

Bezoar is the name given to the masses formed by the accumulation of an indigestible substance anywhere in the gastrointestinal tract. Bezoars are called according to the substances they contain, such as phytobezoars (vegetable or fruit fibres), lactobezoars (milk and its products), trichobezoars (hair), diospyrobezoars (dates), pharmacobezoars (especially ferrous solfate and antiacid drugs), lithobezoars (pieces of stone), plasticobezoars (plastics) and others (sand, gum, mushroom, etc.). The most common form is phytobezoar. Trichobezoar is a rare form of bezoar casused by the accumulation of swallowed head and other body hairs in the gastrointestinal tract, most commonly seen in individuals with hair pulling (trichotillomania) and hair eating (tricophagia) habits. Rapunzel syndrome was first described by Vaughn in 1968,² and is defined as the extension of the trichobezoar from the pylorus into the duodenum, jejunum and even the colon, even if the most common site in the stomach.3

Based on the current literature, trichobezoars in the esophagus are very rare, and isolated esophageal trichobezoars are uncommon, generally related to tube feeding or esophageal disorder (achalasia, epifrenic diverticulum). We report the case of a patient admitted to our hospital for abdominal pain with a voluminous trichobezoar in the esophagus, that required an urgent partial esophageal resection after three unsuccessfull endoscopic procedures, complicated by esophageal rupture in the last one. We conied the definition *Esophageal Rapunzel syndrome* for this case.

Case Report

A 37-year-old female patient was admitted to our hospital with complaints of abdominal pain and loss of wieght in the last year. She reported a history of recurrent abdominal pain and diarrhea, treated with symptomatics. She also referred the habit of eating her hairs (tricophagia) since the age of 7, that required an esophagogastoduodenoscopy (EGD) for the removal of a trichobezoar in the esophagus 4 months ago. She has never consulted a psychiatric for her mental disorder. On admission, she denied nausea and vomiting. The abdomen was not distended. Rebound tenderness, and abdominal guarding and rigidity were not detected. Laboratory tests were all within the normal limits. Three consecutive EGDs were performed trying to remove the trichobezoar seen in the gastroesophageal junction. Unfortunately the last procedure was complicated by the esophageal rupture. An urgent computed tomography (CT) scan of the thorax and abdomen showed a right pleural effusion, a right pneumothorax, and a mass lesion at the gastroesophageal junction that enlarged the esophagus (Figure 1). A right chest tube was immediately placed and an





empiema was diagnosed that required 4 antibiotics. The patient drank methylene blue solution, and a leakage from the chest tube was observed which required an urgent thoracotomy. Exploration revealed a perforated esophagus with an approximately 8 cm lesion extending to the esophagogastric junction in the distal part of the esophagus (Figure 2A-B). Gastric skeletonization by laparotomy and partial esophageal resection by right thoracotomy were performed. The operation was terminated after performing an endto-side esophagogastrostomy. Approximately 8 cm-long trichobezoar was removed (Figure 2C-D). On the 6th postoperative day, chest tube, abdominal drains and nasogastric tube were removed. The patient was discharged in good clinical condition 14 days after the surgical intervention.

Discussion

Trichotillomania is currently considered as a type of impulse control disorder⁴ followed by swallowing the hair (trichophagia), that can have severe consequences including surgical emergencies.^{5,6} As a consequence, early diagnosis and prompt management are crucial.

Trichobezoar occurs when a trichotillomanic patient eats his or her hair after extraction leading to surgical emergency. ^{7,8} Rapunzel syndrome is a rare form of trichobezoar generally resulting from psychiatric disorders like depression, anxiety, obsessive-compulsive disorder and body dysmorphic disorder, ^{9,10} that always require a psychiatric referall. ¹¹ In addition, causes such as mental retardation and family stress can be considered as risk factors for trichobezoar formation. ¹² The prevalence is unclear. Depending on the case series, the symptoms often begin in the twenties and it is more common in women.

Due to the slow growth rate of the trichobezoar, the mass of the bezoar increases gradually, and clinical symptoms appear late in most of the cases. The most common symptoms and findings detected are palpable abdominal mass (88%), followed by abdominal pain (70%), nausea-vomiting (63%), weight loss and fatigue (39%), constipation or diarrhea (32%), and rarely hematemesis (6%). Low level of hemoglobin has been reported in about 62% of the cases. He diagnosis of trichobezoars is based on imaging evidence. The gold standard technique is EGD. Plain radiographs can usually show a non-specific mass. Ultrasound can show the echogenicity of trichobezoars. CT of the abdomen is an effective imaging method to clearly reveal the presence, location and distribution of bezoars. Endoscopy gives the definite diagnosis. Although barium radiographs are used as an imaging method, they are not recommended as they may cause obstruction or perforation.

Serious complications may be encountered when the diagnosis of trichobezoar is delayed. The most common complication is perforation of the stomach and small intestine. Invagination, pancreatitis, intestinal obstruction, hematemesis, gastric ulcer, obstructive jaundice and peritonitis are possible but rare complications. ¹⁶ In the case of untreated trichobezoars, a mortality rate up to 30% has been reported, while perforation and peritonitis have been shown as the causative factors. ¹⁷

Treatment includes surgical removal of the bezoar and professional psychotherapy. While endoscopic treatment can be performed for small-sized ticobezoars, the recommended treatment for the management of cases with large trichobezoars is removal of the mass by laparotomy or laparoscopy, according to the facility and experience. However, treatments such as extracorporeal shock wave, lithotripsy, intragastric application of enzymes (pancreatic

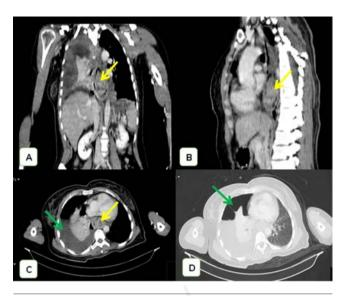

Figure 1. CT scan of the thorax and abdomen. Coronal (A), sagittal (B) and mediastinal window (C) view showing the trichobezoar (yellow arrow), the empyema (C) and the pneumothorax (D) (green arrow).

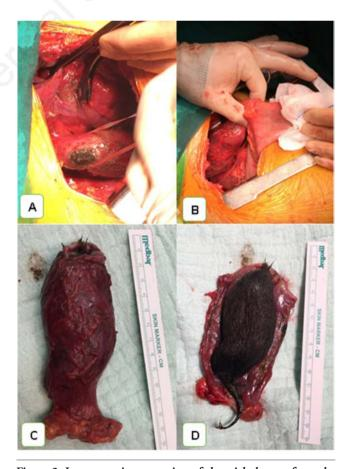

Figure 2. Intraoperative extraction of the trichobezoar from the distal esophagus. Perforated esophagus (A), isolated trichobezoar (B), resected esophagus (C), trichobezoar (D).



lipase, cellulose) and drugs (metoclopramide, acetylcysteine) may provide varying rates of treatment success. ¹⁹ Endoscopy is not recognized as an effective therapeutic option as it needs frequent introduction of the endoscope leading to esophagitis, pressure ulceration and esophageal perforation. Gorter *et al.* showed that endoscopic removal of trichobezoars was successful in only about 5% of the patients, and they found that 100 (92.5%) of 108 patients were treated with laparotomy. ²⁰ In our case, esophageal perforation developed after attempting to remove the trichobezoar endoscopically.

Conclusions

To the best of our knowledge, this is the first case of esophageal trichobezoar. We conied the definition *Esophageal Rapunzel Syndrome* to describe this condition for its similarity for the clinical history, symptoms, physical and pathological features of the bezoar, diagnosis and treatment with the well-known *Rapunzel syndrome*. A prompt diagnosis is essential to avoid severe complications, including esophageal rupture, that can occur also during EGD and requires an urgent surgical intervention. Based on our experience, patient with trichotillomania should be always referred for psychiatric consultation to avoid urgent surgical consequences.

References

- 1. Kajal P, Bhutani N, Tyagi N, et al. Trichobezoar with and without Rapunzel Syndrome in paediatric population: a case series from a tertiary care centre of Northern India. Int J Surg Case Rep 2017;40:23-6.
- Vaughn ED, Sawyers JL, Scott HW: The Rapunzel syndrome: an unusual complication of intestinal bezoar. Surgery 1968;63:339.
- 3. Meier CM, Furtwaengler R. Trichophagia: Rapunzel syndrome in a 7-year-old girl. J Pediatr 2015;166:497.
- Lyons D. Large gastric trichobezoar causing failure to thrive and iron defi ciency anaemia in an adolescent girl: a case report emphasising the imaging findings and review of the literature. BJR 2019:5:20180080.
- Diefenbach GJ, Reitman D, Williamson DA. Trichotillomania:
 A challenge to research and practice. Clin Psychol Rev

- 2000;20:289-30.
- Carr JR, Sholevar EH, Baron DA. Trichotillomania and trichobezoar: A clinical practice insight with report of illustrative case. J Am Osteopath Assoc 2006;106:647–52.
- Pérez E, Sántana JR, García G, et al. Gastric perforation due to trichobezoar in an adult (Rapunzel syndrome). Cir Esp 2005;78:268-70.
- Duke DC, Keeley ML, Geffken GR, Storch EA. Trichotillomania: A current review. Clin Psychol Rev 2010;30: 181-93.
- Bouwer C, Stein DJ. Richobezoars in trichotillomania: Case report and literature overview. Psychosom Med 1998;60:658–60.
- Sehgal VN, Srivastava G. Trichotillomania +/- trichobezoar: Revisited. J Eur Acad Dermatol Venereol 2006;20:911–5.
- Coulter R, Antony MT, Bhuta P, Memon MA. Large gastric trichobezoar in a normal healthy woman: Case report and review of pertinent literature. South Med J 2005;98:1042-4.
- 12. Malpani A, Ramani SK, Wolverson MK. Role of sonography in trichobezoars. J Ultrasound Med 1988;7:661-3.
- Kılınçaslan H, Aydoğdu I, Küçükkoç M, et al. Approach to Trichobezoar Cases in Children: Literature Review. Bezmialem Sci 2014;1:26-30.
- Newman B, Girdany BR. Gastric trichobezoars sonographic and computed tomographic appearance. Pediatr Radiol 1990;20:526-7.
- 15. Naik S, Gupta V, et al. Rapunzel syndrome reviewed and redefined. Dig Surg 2007;24:157-61.
- Eng K, Kay M. Gastrointestinal bezoars: history and current treatment paradigms. Gastroenterol Hepatol (NY) 2012;8:776-8.
- 17. Phillips MR, Zaheer S, Grugas GT. Gastric trichobezoar: case report and literature review. Mayo Clin Proc 1998;737:653-6.
- Fallon SC, Slater BJ, Larimer EL, et al. The surgical management of Rapunzel syndrome: a case series and literature review. J Pediatr Surg 2013;48:830-4.
- 19. Mohammed AA, Arif SH, Qadir RH, et al. Surgical extraction of a giant trichobezoar: A rare presentation. Int J Case Rep Images 2018;9.
- Kanetaka K, Azuma T, Ito S, et al. Two-channel method for retrieval of gastric trichobezoar: Report of a case. J Pediatr Surg 2003;38:e7.
- Gorter RR, Kneepkens CM, Mattens EC, et al. Management of trichobezoar: case report and literature review. Pediatr Surg Int 2010;26:457-3.

